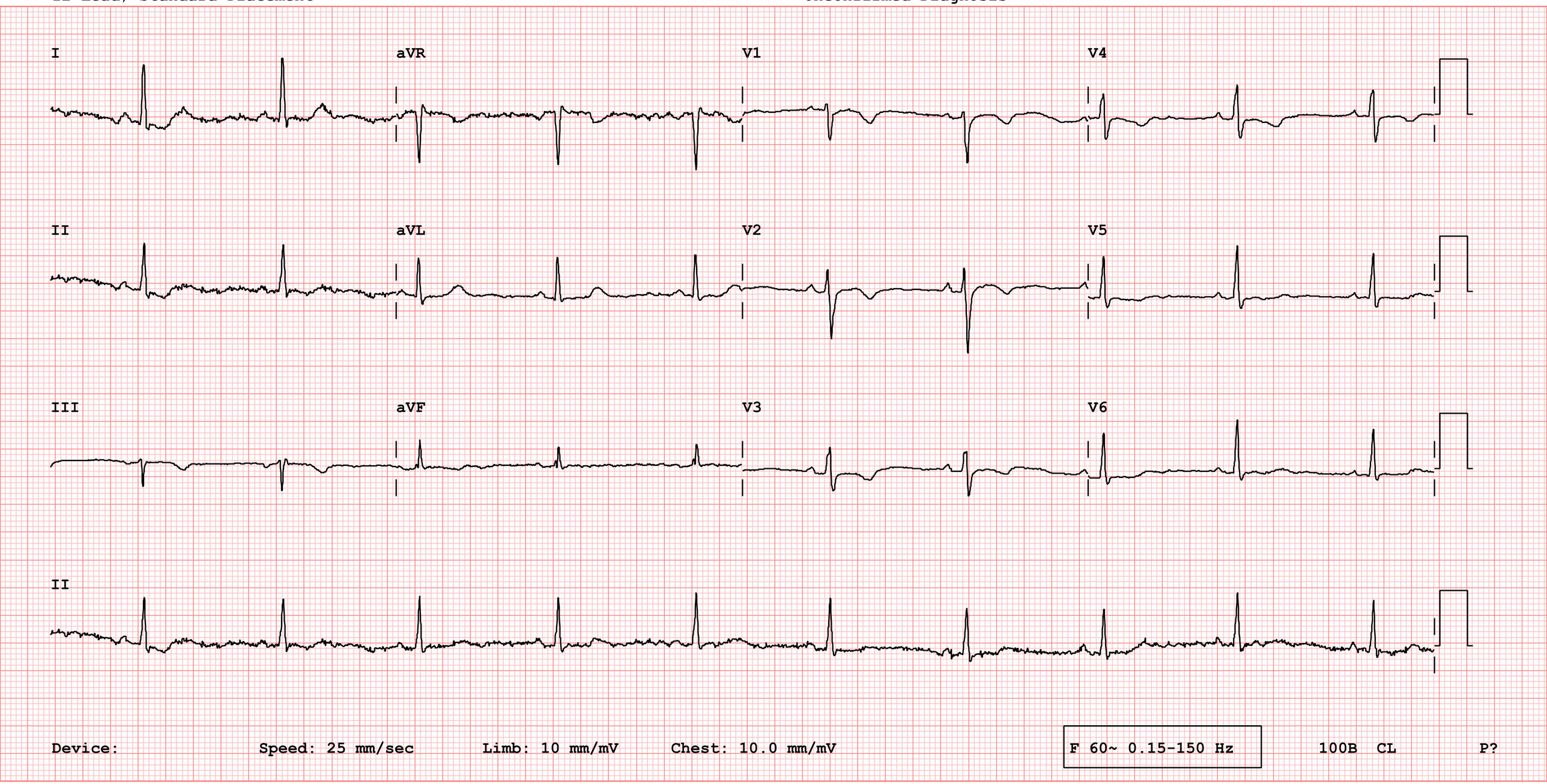
ATIKEM KAVITHA 29/08/2020 19:00:29

44 Years Female SRINIVASA HEART CENTRE,HNK,WGL.

Rate	61	. SINUS RHYTHM	normal P axis, V-rate 50- 99
RR	984	. NONSPECIFIC INTRAVENTRICULAR CONDUCTION DELAY	QRSd >115mS, not LBBB/RBBB
PR	139	. NONSPECIFIC T ABNORMALITIES, ANTERIOR LEADS	T <-0.10mV, V2-V4
QRSD	120		
QT	406		
QTcB	409		
QTcF	408		
--AXIS--			
P	0		
QRS	22		
T	-8		

- ABNORMAL ECG -

12 Lead; Standard Placement Unconfirmed Diagnosis



Device: Speed: 25 mm/sec Limb: 10 mm/mV Chest: 10.0 mm/mV F 60~ 0.15-150 Hz 100B CL P?